Χ

CIRCULATORY SYSTEM

- ➤ Blood is a special connective tissue consisting of a fluid matrix, plasma, and formed elements.
- ➤ Plasma is a straw coloured, viscous fluid constituting nearly 55 per cent of the blood. 90-92 per cent of plasma is water and proteins contribute 6-8 per cent of it. Fibrinogen, globulins and albumins are the major proteins
- Erythrocytes or red blood cells (RBC) are the most abundant of all the cells in blood
- ➤ These molecules play a significant role in transport of respiratory gases. RBCs have an average life span of 120 days after which they are destroyed in the spleen (graveyard of RBCs).
- Leucocytes are also known as white blood cells (WBC) as they are colourless due to the lack of haemoglobin. They are nucleated and are relatively lesser in number which averages 6000-8000 mm–3 of blood. Leucocytes are generally short lived.
- ➤ Platelets also called thrombocytes, are cell fragments produced from megakaryocytes (special cells in the bone marrow). Blood normally contains 1,500,00-3,500,00 platelets mm−3. Platelets can release a variety of substances most of which are involved in the coagulation or clotting of blood. A reduction in their number can lead to clotting disorders which will lead to excessive loss of blood from the body
- ABO grouping ABO grouping is based on the presence or absence of two surface antigens (chemicals that can induce immune response) on the RBCs namely A and B. Similarly, the plasma of different individuals contain two natural antibodies (proteins produced in response to antigens).

Blood group	Antigen(s) present on the red blood cells	Antibodies present in the serum	Genotype(s)
Α	A antigen	Anti-B	AA or AO
В	B antigen	Anti-A	BB or BO
АВ	A antigen and B antigen	None	АВ
0	None	Anti-A and Anti-B	00

- ➤ Heart, the mesodermally derived organ, is situated in the thoracic cavity, in between the two lungs, slightly tilted to the left. It has the size of a clenched fist. It is protected by a double walled membranous bag, pericardium, enclosing the pericardial fluid. Our heart has four chambers, two relatively small upper chambers called atria and two larger lower chambers called ventricles. A thin, muscular wall called the interatrial septum separates the right and the left atria, whereas a thickwalled, the inter-ventricular septum, separates the left and the right ventricles
- ➤ The atrium and the ventricle of the same side are also separated by a thick fibrous tissue called the atrio-ventricular septum. However, each of these septa are provided with an opening through which the two chambers of the same side are connected

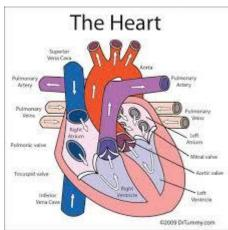

> patch of this tissue is present in the right upper corner of the right atrium called the sino-atrial node (SAN). Another mass of this tissue is

seen in the lower left corner of the right atrium close to the atrioventricular septum called the atrioventricular node (AVN). A bundle of nodal fibres

ARTERIES VERSUS VEINS

Veins	
Carry blood to the heart, carry deoxygenated blood (except pulmonary vein)	
Normally dark red in color	
3. Thin walls/less elastic	
ves	
pulse	
To Heart	
Venule Vein	
ø	